



Published in final edited form as:

Mol Genet Metab. 2018 June ; 124(2): 131–134. doi:10.1016/j.ymgme.2018.04.010.

Natural history of echocardiographic abnormalities in mucopolysaccharidosis III

Carolyn M. Wilhelm^{a,*}, Kristen V. Truxal^{b,e}, Kim L. McBride^{b,c,e}, John P. Kovalchin^{a,e}, Kevin M. Flanigan^{d,e,f}

^aDivisions of Cardiology, Nationwide Children's Hospital, Columbus, OH, United States

^bDivisions of Genetic and Genomic Medicine, Nationwide Children's Hospital, Columbus, OH, United States

^cCenter for Cardiovascular Research, Nationwide Children's Hospital, Columbus, OH, United States

^dCenter for Gene Therapy, Nationwide Children's Hospital, Columbus, OH, United States

^eDepartments of Pediatrics, Nationwide Children's Hospital, Columbus, OH, United States

^fDepartments of Neurology, The Ohio State University, Columbus, OH, United States

Abstract

Background: Mucopolysaccharidosis (MPS) type III, Sanfilippo Syndrome, is an autosomal recessive lysosomal storage disorder. MPS I and II patients often develop cardiac involvement leading to early mortality, however there are limited data in MPS III. The objective of this study is to describe cardiac abnormalities in a large group of MPS III patients followed in a longitudinal natural history study designed to determine outcome measures for gene transfer trials.

Methods: A single center study of MPS III patients who were enrolled in the Nationwide Children's Hospital natural history study in 2014. Two cardiologists reviewed all patient echocardiograms for anatomic, valvular, and functional abnormalities. Valve abnormalities were defined as abnormal morphology, trivial mitral regurgitation (MR) with abnormal morphology or at least mild MR, and any aortic regurgitation (AR). Abnormal left ventricular (LV) function was defined as ejection fraction < 50%. Group comparisons were assessed using two-sample *t*-tests or Wilcoxon rank sum tests for continuous variables and chi-square or Fisher's exact tests for categorical variables.

Results: Twenty-five patients, 15 Type A and 10 Type B MPS III, underwent 45 echocardiograms. Fifteen patients (60%) demonstrated an abnormal echocardiographic finding with age at first abnormal echocardiogram within the study being 6.8 ± 2.8 years. Left-sided valve abnormalities were common over time: 7 mitral valve thickening, 2 mitral valve prolapse, 16 MR (8 mild, 8 trivial), 3 aortic valve thickening, and 9 AR (7 mild, 2 trivial). Two patients had asymmetric LV septal hypertrophy. No valvular stenosis or ventricular function abnormalities were

*Corresponding author at: Rainbow Babies and Children's Hospital, 11100 Euclid Avenue, MS RBC 6011, Cleveland, OH 44106, United States. Carolyn.Wilhelm@uhhospitals.org (C.M. Wilhelm).

noted. Incidental findings included: mild aortic root dilation (2), bicommissural aortic valve (1), and mild tricuspid regurgitation (3).

Conclusions: Individuals with Sanfilippo A and B demonstrate a natural history of cardiac involvement with valvular abnormalities most common. In short-term follow up, patients demonstrated only mild progression of abnormalities, none requiring intervention. Valvular disease prevalence is similar to MPS I and II, but appears less severe. These findings raise no specific concerns for gene transfer trials in patients in this age range.

Keywords

Mucopolysaccharidosis; Echocardiogram; Cardiac; Gene transfer

1. Introduction

Mucopolysaccharidosis (MPS) type III, Sanfilippo Syndrome, is an autosomal recessive lysosomal storage disorder with four described subtypes typically diagnosed in early childhood [1]. Patients with MPS disorders lack one of many enzymes necessary for glycosaminoglycan (GAG) breakdown, and as a result have an accumulation of GAGs in various tissues within the body [2]. The proposed mechanism for cardiac involvement in MPS is accumulation of GAGs within the cardiac valves, coronary arteries, great vessels, and cardiac myocytes [3,4]. MPS I and II patients often develop cardiac involvement leading to early mortality, with reports of adult MPS patients who have been treated or have attenuated disease phenotypes surviving to require cardiac valve replacement, coronary artery disease interventions, and treatment for heart block and heart failure [5]. Cardiac involvement described in children with MPS I and II - two MPS disorders with the most clinical similarities to MPS III - includes abnormal valve morphology resultant in valve dysfunction, ventricular dysfunction, and asymmetrical left ventricular hypertrophy [6–8].

There are limited data on cardiac involvement in patients with MPS III [9]. Unlike several other MPS disorders, there is no available enzyme replacement therapy nor has there been a satisfactory response to hematopoietic stem cell transplant as seen in MPS I. With new treatments such as viral gene transfer and enzyme replacement therapies being evaluated in clinical trials, it is important to define the prevalence of cardiac involvement in this patient population, in order to differentiate this from any cardiac complications arising from experimental therapies as well as to anticipate future health care needs should one of these therapies prove successful in improving life expectancy. The objective of this study is to describe cardiac abnormalities in a large group of MPS III patients followed in a longitudinal natural history study designed to determine outcome measures for gene transfer trials.

2. Materials and methods

This study is a single center study of MPS III patients who were enrolled in the Nationwide Children's Hospital natural history study which enrolled patients in 2014 with a year-long follow up [10]. Two cardiologists reviewed all patient echocardiograms performed at Nationwide Children's Hospital during the course of the study for anatomic, valvular, and

functional abnormalities. Four patients had studies performed at outside facilities. Direct image visualization was performed for one of these patients. For the other three patients, data was obtained from finalized echocardiogram reports. Valve abnormalities were defined as abnormal valve morphology, trivial mitral regurgitation (MR) with abnormal morphology or at least mild MR, or any amount of aortic regurgitation (AR). Valvular regurgitation was graded using the guidelines and standards reported by the American Society of Echocardiography (ASE) [11]. Abnormally decreased left ventricular (LV) function was defined as ejection fraction < 50% by Simpson's method. Ventricular dimensions were evaluated by 2 dimensional M-mode measurements for hypertrophy or dilation as per ASE guidelines [12]. Group comparisons were assessed using two-sample *t*-tests or Wilcoxon rank sum tests for continuous variables and chi-square or Fisher's exact tests for categorical variables.

3. Results

Twenty-five MPS III patients, 15 Type A and 10 Type B, underwent 45 echocardiograms as a part of the Nationwide Children's Hospital natural history study. Fifteen patients (60%) demonstrated an abnormal echocardiographic finding during the study, with age at first abnormal echocardiogram within the study being 6.8 ± 2.8 years.

At the time of first echocardiogram, patients displayed evidence of cardiac abnormalities (Table A.1) including 6 patients with abnormal mitral valve morphology and 12 with mitral valve regurgitation; 5 patients with abnormal aortic valve morphology and 8 aortic valve regurgitation; and 2 patients displayed left ventricular hypertrophy. There was a trend towards older patients having a higher degree of mitral regurgitation at the first echocardiogram ($p = .0551$). No age difference was noted with other echocardiographic abnormalities. Patients with MPS III subtype B had a higher incidence of mitral valve regurgitation at time of first echocardiogram ($p = .016$) (Table A.2), although the cohort of patients with subtype B were, on average, older than those with subtype A (8.7 years at enrollment versus 4.96). There were no other differences noted with other echocardiographic abnormalities between subtypes.

During the course of the study, abnormalities detected in this patient population included aortic and mitral valve abnormalities, aortic and mitral valve regurgitation, and asymmetric left ventricular hypertrophy with no difference noted between subtypes A and B over time (Table A.3). Left-sided valve abnormalities were most common over time (Fig. A.1): 7 mitral valve thickening, 2 mitral valve prolapse, 16 mitral regurgitation (8 mild, 8 trivial), 3 aortic valve thickening, and 9 aortic regurgitation (7 mild, 2 trivial). Two patients had asymmetric LV septal hypertrophy. No patients demonstrated evidence of valvular stenosis or ventricular dysfunction during the course of the study. Incidental findings included two patients with mild aortic root dilation, one patient with bicommissural aortic valve, and three patients with mild tricuspid regurgitation. Of the 9 patients who demonstrated significant valve findings during the course of the study, only 3 were noted to have an abnormality on cardiac auscultation by the investigators (a neuromuscular physician and two clinical geneticists) in the form of a Grade I to II systolic ejection murmur.

4. Discussion

Children with Sanfilippo A and B in this study demonstrate a natural history of cardiac involvement, with valvular abnormalities most common. This is similar to findings reported in studies with a smaller number of patients with MPS III [2–4,6,7,9,13–15]. Mitral and aortic valve abnormalities were more common than tricuspid or pulmonary valve involvement. Mitral valve disease was more prevalent in the older children in the study, but no correlation with age was seen among the other abnormalities. Overall, valvular disease prevalence is similar to MPS I and II, but appears less severe [5,8]. Two patients in our study also demonstrated aortic root dilation which may be an incidental finding, however this has also been previously reported in the literature [15]. In short-term follow up, patients demonstrated only mild progression of abnormalities, none requiring intervention.

These findings raise no specific safety concerns for viral gene transfer and other therapeutic trials in patients in this age range. This study was limited to children with the more typical severe childhood presentation of MPS IIIA and IIIB, but who were not in the end stages of disease. Future areas of needed study include larger cohorts of patients with attenuated forms of MPS III, including adults, comprising a significant minority of affected patients in many populations throughout the world. Additionally, this study did not include electrocardiography, in which abnormalities such as heart block have been described in patients with MPS II and VI and even in adults with MPS III [5].

Enzyme replacement therapies for other MPS disorders have not reversed already established valvular disease, though may stabilize it [14]. It remains to be seen whether a successful viral gene transfer therapy would result in a similar cardiac outcome. Viral serotype and tropism may have an influence in mediating any direct effects in excess of those mediated by uptake of circulating enzyme.

Physical findings early in the course of MPS III can be subtle, and the discovery of a thickened or leaking left-sided cardiac valve can be one more clue to add to others that might be present at that time, such as: hirsutism, hepatomegaly, coarsening of the hair and facial features, recurrent otitis media, and hearing loss. Early recognition of the physical findings of MPS III will be all the more critical should an effective therapy be found; without their recognition, these children often go undiagnosed for the period of time during which their only obvious symptoms are developmental delay and behavioral issues. As a neuro-degenerative lysosomal storage disorder, earlier therapy may be expected to have a better outcome.

Acknowledgements

The performance of this study was supported by grants from A Cure For Kirby (The Children's Medical Research Foundation), Ben's Dream (The Sanfilippo Research Foundation), A Life For Elisa (The Sanfilippo Children's Research Foundation). This work received support from Ohio State University/NCH Center for Clinical and Translational Science under an NIH Clinical and Translational Science Award (CTSA grant UL1TR001070). KVT received fellowship support from the Cure Sanfilippo Foundation. The authors wish to acknowledge the assistance of K. Kunkler, study coordinator, and to thank all patients and their families for their participation.

Appendix A. Appendix

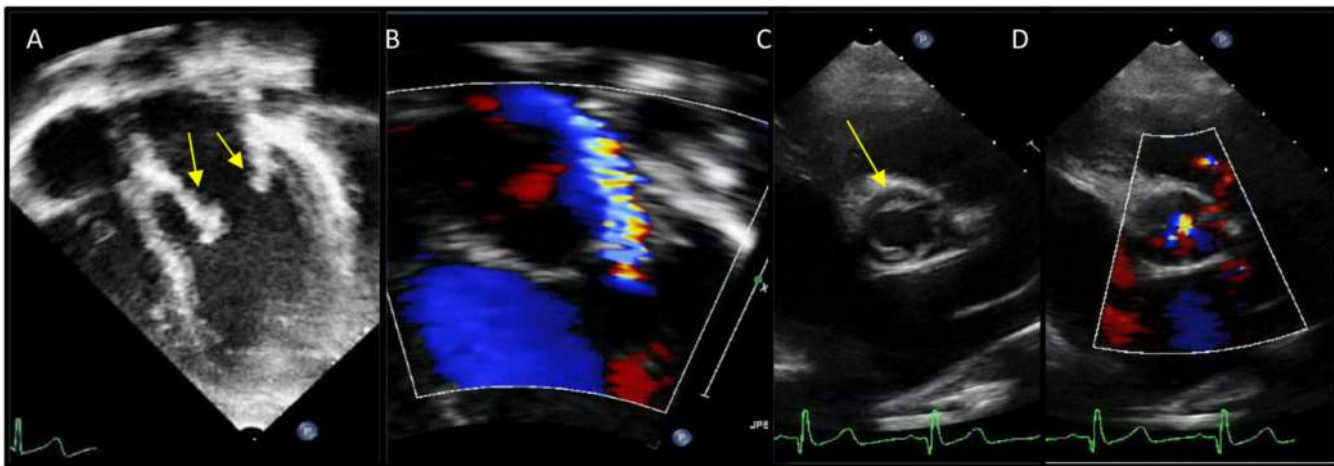

Fig. A.1.
 Echocardiographic Detection of Valve Abnormalities in MPS III.
 A. 2-dimensional apical four chamber view of the heart demonstrating mitral valve leaflets that appear dysplastic and thickened (yellow arrows).
 B. Magnified four chamber image with color Doppler over the mitral valve demonstrates a narrow jet of mild mitral valve regurgitation.
 C. 2-dimensional short axis view at the base of the heart with the aortic valve en face appears to have thickened valve leaflet tips (yellow arrow).
 D. Short axis image at the base of the heart with color Doppler over the aortic valve demonstrates a narrow, central jet of mild aortic valve regurgitation. (For interpretation of the references to colour in this figure legend, the reader is referred to the web version of this article.)

Table A.1

Echocardiographic abnormalities at first echocardiogram.

Variable		N	Median age (years)	Interquartile range	p-Value
Mitral valve abnormality	None	19	5.3	(4.2,8)	0.3237
	Yes	6	8.5	(6.4,9.3)	
Aortic valve abnormality	None	20	5.9	(4.2,8.7)	0.7085
	Yes	5	5	(4.7,9.2)	
Mitral regurgitation	None	13	4.7	(3.4,5.8)	0.0551**
	Trivial	6	7.9	(4.2,11)	
	Mild	6	8.5	(6.4,9.4)	
Aortic regurgitation	None	17	5.3	(3.4,8)	0.5075
	Trivial	2	6.1	(5.8,6.4)	
	Mild	6	7.85	(5,9.3)	
Left ventricular hypertrophy	None	23	5.8	(4.2,9.3)	0.5476
	Yes	2	4.65	(2.8,6.5)	

Table A.2

Echocardiographic abnormalities at first echocardiogram by subtype.

Variable		Type A N (%)	Type B N (%)	p-Value
Aortic regurgitation	None	10 (67)	7 (70)	0.670
	Trivial	2(13)	0 (0)	
	Mild	3 (20)	3 (30)	
Mitral regurgitation	None	11 (73)	2 (20)	0.016**
	Trivial	1 (7)	5 (50)	
	Mild	3 (20)	3 (30)	
Mitral valve abnormality	None	13 (87)	6 (60)	0.175
	Yes	2(13)	4 (40)	
Aortic valve abnormality	None	12 (73)	8 (80)	1.000
	Yes	3 (27)	2 (20)	
Left ventricular hypertrophy	None	14 (93)	9 (90)	1.000
	Yes	1 (7)	1 (10)	

Table A.3

Echocardiographic abnormalities overall by subtype.

Variable		Type A N (%)	Type B N (%)	p-Value
Aortic regurgitation	None	10 (67)	6 (60)	0.466
	Trivial	2(13)	0 (0)	
	Mild	3 (20)	4 (40)	
Mitral regurgitation	None	7 (47)	2 (20)	0.271
	Trivial	3 (20)	5 (50)	
	Mild	5 (33)	3 (30)	
Mitral valve abnormality	None	11 (73)	6 (60)	0.668
	Yes	4 (27)	4 (40)	
Aortic valve abnormality	None	11 (73)	8 (80)	1.000
	Yes	4 (27)	2 (20)	
Left ventricular hypertrophy	None	14 (93)	9 (90)	1.000
	Yes	1 (7)	1 (10)	

References

- [1]. Braunlin EA, Harmatz PR, Scarpa M, Furlanetto B, ampmann C, Loehr JP, et al., Cardiac disease in patients with Mucopolysaccharidosis: presentation, diagnosis, and management, *J. Inherit. Metab. Dis.* 34 (2011) 1183–1197. [PubMed: 21744090]
- [2]. Wang RY, Covault KK, Halcrow EM, Gardnder AJ, Cao X, Newcomb RL, et al., Carotid intima-media thickness is increased in patients with Mucopolysaccharidoses, *Mol. Genet. Metab.* 104 (4) (2011) 592–596. [PubMed: 21963080]
- [3]. Borgia F, Pezzullo E, Lomoriello VS, Sorrentino R, Iudice FL, Coccozza S, et al., Myocardial deformation in pediatric patients with mucopolysaccharidoses: a two-dimensional speckle tracking echocardiography study, *Echocardiography* 34 (2017) 240–249. [PubMed: 28070903]

- [4]. Leal GN, De Paula AC, Leone C, Kim C, Echocardiographic study of paediatric patients with Mucopolysaccharidosis, *Cardiol. Young* 20 (2010) 254–261. [PubMed: 20416133]
- [5]. Braunlin E, Wang R, Cardiac issues in adults with the mucopolysaccharidoses: current knowledge and emerging needs, *Heart* 0 (2016) 1–6. [PubMed: 26660869]
- [6]. Gross D, Williams JC, Caprioli C, Dominguez B, Howell R, Echocardiographic abnormalities in the Mucopolysaccharide storage diseases, *Am. J. Cardiol.* 61 (1988) 170–176. [PubMed: 3122547]
- [7]. Mohan UR, Hay AA, Cleary MA, Wraith JE, Patel RG, Cardiovascular changes in children with mucopolysaccharide disorders, *Acta Paediatr.* 91 (2002) 799–804. [PubMed: 12200906]
- [8]. Kampmann C, Beck M, Morin I, Loehr JP, Prevalence and characterization of cardiac involvement in hunter syndrome, *J. Pediatr.* 159 (2011) 327–331. [PubMed: 21529823]
- [9]. Fesslova V, Corti P, Sersale G, Rovelli A, Russo P, Mannarino S, et al., The natural course and the impact of therapies of cardiac involvement in mucopolysaccharidoses, *Cardiol. Young* 19 (2009) 170–178. [PubMed: 19195419]
- [10]. Truxal KV, Fu H, McCarty DM, McNally KA, Kunkler KL, Zumberge NA, et al., A prospective one-year natural history study of mucopolysaccharidosis types IIIA and IIIB: implications for clinical trial design, *Mol. Genet. Metab.* 119 (3) (2016 11) 239–248. [PubMed: 27590925]
- [11]. Zoghbi WA, Adams D, Bonow RO, Enriquez-Sarano M, Foster E, Grayburn PA, et al., Recommendations for noninvasive evaluation of native Valvular regurgitation: a report from the American Society of Echocardiography Developed in Collaboration with the Society of Cardiovascular Magnetic Resonance, *J. Am. Soc. Echocardiogr.* 30 (4) (2017 4) 303–371. [PubMed: 28314623]
- [12]. Lopez L, Colan SD, Frommelt PC, Ensing GJ, Kendall K, Younoszai AK, et al., Recommendations for quantification methods during the performance of a pediatric echocardiogram: a report from the Pediatric Measurements Writing Group of the American Society of Echocardiography Pediatric and Congenital Heart Disease Council, *J. Am. Soc. Echocardiogr.* 23 (5) (2010 5) 465–495. [PubMed: 20451803]
- [13]. Dangel JH, Cardiovascular changes in children with mucopolysaccharide storage diseases and related disorders- clinical and echocardiographic findings in 64 patients, *Eur. J. Pediatr.* 157 (1998) 534–538. [PubMed: 9686810]
- [14]. Lin HY, Chuang CK, Chen MR, Lin SM, Hung CL, Chang CY, et al., Cardiac structure and function and effects of enzyme replacement therapy in patients with mucopolysaccharidoses I, II, IVA and VI, *Mol. Genet. Metab.* 117 (4) (2016 4) 431–437. [PubMed: 26899310]
- [15]. Bolourchi M, Renella P, Wang RY, Aortic root dilatation in mucopolysaccharidosis I-VII, *Int. J. Mol. Sci.* 17 (12) (2016 11 29).